



What Can Medical Imaging Tell Us About Multiple Sclerosis?*

Adam Craig and Carl Taswell†

Abstract

Multiple sclerosis (MS) is a progressive neurodegenerative disorder that induces complex patterns of anatomical, biochemical and pathophysiological changes in the human nervous system. Identifying these changes helps clinicians and researchers to distinguish MS from other disorders with similar symptoms. Tracking them over time is necessary to monitor the efficacy of treatments and assess patients' changing needs. For these purposes, clinicians and researchers rely mainly on two medical imaging modalities: magnetic resonance imaging (MRI) and positron emission tomography (PET). The most common protocols for these two technologies have complementary roles, with T1-weighted and T2-weighted MRI revealing structural changes, such as lesions and demyelination, and PET detecting local changes in energy consumption, indicative of brain and nervous system activity. However, experimental approaches to MRI and PET show potential for expanding the capabilities of both. PET has untapped versatility due to its ability to detect signals from a wide variety of radiotracers, each of which helps to track concentrations of a specific class of disease-relevant molecules. Furthermore, the utility of PET for MS has increased in recent years due to improvements in entire-body PET scanners, which allow more accurate imaging of the entire nervous system. In this review, we summarize how clinicians currently use imaging to diagnose and monitor MS. We then survey experimental imaging protocols and the evidence for and against their applicability to MS.

Keyphrases

Multiple sclerosis, medical imaging, magnetic resonance imaging, positron emission tomography, radiotracers.

Contents

[Introduction](#) 1

[MRI for anatomic imaging](#) 1

[PET Safety considerations](#) 3

[PET for measuring brain activity](#) 3

[PET for detecting myelin](#) 3

[PET for detecting inflammation](#) 3

[Conclusion](#) 4

[Citation](#) 5

[Affiliations](#) 5

[References](#) 5

Introduction

This review is an expansion of a presentation given at the 2024 Brain Health Alliance Spring Symposium. The original purpose of the presentation was to introduce non-specialists, including patients and their caregivers, to key concepts in imaging relevant to MS diagnosis, monitoring, and research (see Figure 1). This report covers the same topics with the same intent but in more detail. We initially set out to answer a series of questions that a patient or caregiver is likely to have when learning about the applicability of medical imaging to MS:

- Why use medical imaging at all? 3
- What kinds of medical imaging are available? 6
- Are they safe? 12
- Are the conclusions drawn from them reliable? 9
- What is the current state of the art? 15
- What improvements might we see over the next few years? 15

To answer each question, we searched for scholarly articles, both primary research articles and other literature reviews, published within the past ten years that partially or fully addressed these questions. We then compared and summarized the reported results, highlighting concordances and caveats.

MRI for anatomic imaging

MRI is an imaging modality that uses magnetic fields. Different procedures use this same technology to capture different kinds of information (illustrated in Figure 2). T1-weighted and T2-weighted structural MRI detect the shape and density of tissue (Mikulis and Roberts 2007). Diffusion tensor MRI (DT-MRI) detects the density and orientation of white matter (myelinated axons) (Andersen et al. 2018). Functional MRI (fMRI) measures blood flow and oxygenation change, typically

*Presented 2024-06-22 at EPSMS 2024 with slides and video.

†Correspondence to ctaswell@bhavi.us.



Figure 1: Humans are not spherical cows floating in a vacuum but instead have complex physical structure. Imaging can help clinicians and researchers identify structural differences in the brain and nervous system as well as local changes in the concentrations of key molecules. Reprinted from public domain <https://en.wikipedia.org/wiki/File:SphericalCow2.gif>, created by Ingrid Kallick of the NASA Space Telescope Science Institute.

at 1-2 seconds between samples, usually as proxies for brain activity (Rocca et al. 2022). Magnetic Resonance Spectroscopy (MRS) estimates concentrations of metabolites, including neurotransmitters GABA and glutamate (Mikulis and Roberts 2007).

MRI does not involve exposure to ionizing radiation but does expose patients and technicians to strong electromagnetic fields (EMF) (Keevil et al. 2022). In the US, MRI centers must comply with Food and Drug Administration (FDA) regulations that limit the intensity of EMF exposure (Delfino 2015). These have also become *de facto* standards in the European Union, where efforts to harmonize the regulations in different member countries continue (Certaines and Cathelineau 2001). The most important contraindication for MRI is metal in the body, because strong magnetic fields can heat metal to dangerous temperatures (Keevil et al. 2022; Certaines and Cathelineau 2001). Structural MRI has become one of the most common ways of diagnosing MS, but several other conditions that cause lesions in the brain and spinal cord look similar in MRI images (Geraldès et al. 2018). The authors of (Geraldès et al. 2018) propose the MIMICS acronym to help radiologists remember to look for key features indicative of one or more of these other diagnoses (Table 1).

MRI can help distinguish between relapsing-remitting MS (RRMS) and primary progressive MS (PPMS) (Siger 2022). In the brains and spinal cords of RRMS patients, T2-weighted MRI with contrast enhancement shows more focal lesions and acute inflammatory lesions, indicative of localized damage during the relapsing phase (Siger 2022). In PPMS patients, MRI reveals more features of chronic inflammation, including slowly evolving/expanding lesions (SELs), leptomeningeal enhancement (LME), and brain and spinal cord atrophy (Siger 2022). Diffuse spinal cord abnormalities are also more common in PPMS (Siger 2022). PPMS patients tend to have more cortical lesions, which corre-

Table 1: Some MS mimics and their differentiating features, summarized from (Geraldès et al. 2018).

| Condition | M1 | I1 | M2 | I2 | C | S |
|---|----|----|----|----|---|---|
| infection, other inflammatory, neoplasm | o | o | x | x | x | x |
| neuromyelitis optica spectrum disorders | x | o | x | x | o | o |
| cerebrovascular disease and aging | x | x | o | o | x | o |
| migraine | x | x | x | o | x | o |
| leukodystrophies, mitochondrial disease | x | o | x | x | o | o |
| metabolic disorder | x | x | x | x | x | o |

Columns: M1 = meningeal enhancement (of contrast at edge of meninges), I1 = indistinct border or increasing lesion size, M2 = macrobleeds or microbleeds, I2 = cortical or lacunar infarcts (areas of dead tissue), C = cavities, complete ring enhancement, or calcifications, S = symmetrical lesions, lesions that spare U-fibres, siderosis, or spinal cord extensive lesions.

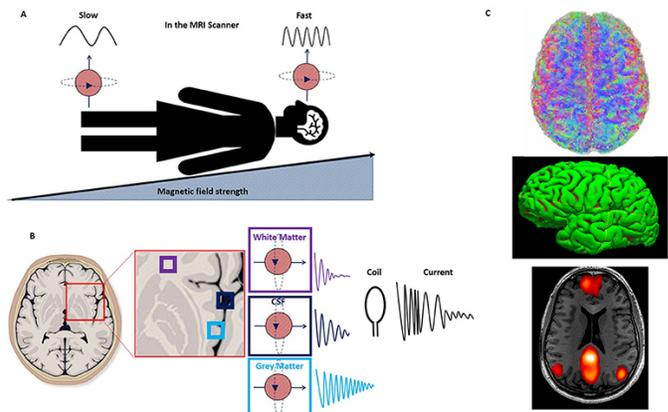

Figure 2: A. The MRI machine generates a magnetic field with varying strength over the length of the person's body. Greater field strengths impart more spin to protons, mainly those in hydrogen nuclei. B. When we relax the magnetic field, the protons release the energy they gained from it as smaller electromagnetic waves that we can detect with a metal coil. Different tissues constrain the movements of hydrogen protons in different ways, influencing the amount of energy they absorb and release. C. Top: Diffusion tensor imaging is an MRI procedure that allows us to trace the directions of tracts of white matter. Middle: T1- and T2-weighted structural MRI enable us to measure the volume and shape of tissue. Bottom: Functional MRI measures the volume and oxygenation level of blood in the brain, which can serve as a proxy for brain activity. Reprinted from Broadhouse 2019 per CC BY 4.0 license.

late with greater cognitive deficits, but focal lesions can also occur in RRMS patients, as in Figure 3 (Siger 2022).

One of the most important features for tracking the progression of MS is chronically low-intensity regions in T1-weighted images ("black holes") in the brain, which indicate severe demyelination and nerve damage (Siger 2022). Increases in size and number of black holes indicate progression in PPMS and transition from RRMS to secondary progressive MS (SPMS) (Siger 2022). Since they can blend in as dark spots

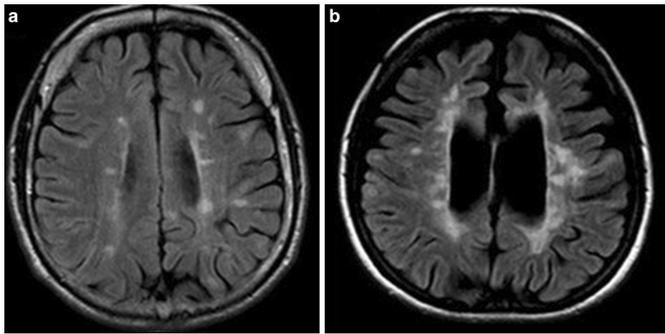

Figure 3: The images show axial plane brain MRI scans of two atypical PPMS patients with multiple focal lesions in periventricular, deep, and juxtacortical white matter, even though these are more common in RRMS. Reprinted from Siger 2022 per CC BY 4.0 license.

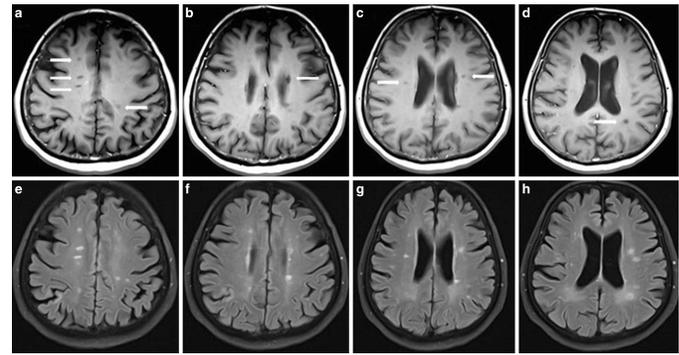

Figure 4: Examples of black holes indicated by white arrows in four PPMS patients. Top row: Axial T1-weighted spin-echo images. Bottom row: Axial fluid attenuated inversion recovery (FLAIR) images with corresponding hyperintense lesions in the same locations. Reprinted from Siger 2022 per CC BY 4.0 license.

against a dark background, as in the top row of Figure 4, researchers have developed axial fluid attenuated inversion recovery (FLAIR), an MRI imaging pulse and gradient sequence setting that inverts the brightness of the black holes, making them appear as bright white dots that are easier to see, as in the bottom row of Figure 4.

PET Safety considerations

PET requires the injection of tracers that emit ionizing radiation. Researchers have thoroughly studied how much radiation each organ of the body receives from a dose of a given size. The cancer risk associated with a single dose is proportional to the amount used and the body usually clears the tracer in a matter of hours or days (Devine and Mawlawi 2010). In the US and Europe, in addition to the usual standards for safety and efficacy that apply to all pharmaceuticals, radiotracers must meet requirements for radiation safety (Herscovitch 2022; Ballinger and Kozirowski 2017). A common guiding principle known as *As Low As Reasonably Achievable* (ALARA) dictates that the radiologist should use the smallest dose of tracer that provides the imaging contrast needed to achieve the objective of the imaging procedure (Susselman 2015; Musolino et al. 2008).

In clinical settings in the US, a specialist known as a Certified Nuclear Medicine Technologist (CNMT) takes responsibility for the key safety considerations of PET imaging (Neal 2020). A CNMT holds a certification from the Nuclear Medicine Technology Certification Board (<https://www.nmtcb.org/>). Their responsibilities typically include working directly with the patient, discussing the safety and appropriateness of a scan, working directly with clinicians to evaluate suitability of imaging procedures, calibrating, inspecting, and operating scanners, administering radiopharmaceuticals and tracers, monitoring the patient's wellbeing during the procedure, and assessing the technical quality of imaging data (Neal 2020; Mann et al. 2017).

PET for measuring brain activity

PET is a versatile imaging technology that introduces radioactive molecules (radiotracers) into the body and tracks how they distribute themselves (Paula Faria et al. 2014). The most widely used tracer, [¹⁸F]Fluorodeoxyglucose PET (FDG-PET), concentrates in areas of high glucose consumption, including in health, active areas of the brain, whereas areas of reduced brightness in the FDG-PET scan indicate lower brain activity (Paula Faria et al. 2014). MS, Alzheimer's, Parkinson's, and

other conditions all have characteristic spreading patterns of progressively reduced brain or nervous system activity, making FDG-PET a valuable tool for differential diagnosis and monitoring (Minoshima et al. 2022) (see Figure 5).

PET for detecting myelin

The past decade has seen new technologies move from the research phase to clinical practice, including entire-body PET scans and amyloid-binding radiotracers.

All radiotracers that bind to beta-amyloid proteins also bind to white matter, even without beta-amyloid (Morbelli et al. 2018). Sites of lower brightness in amyloid PET match black holes in T1-weighted MRI and white matter lesions in T2-weighted MRI, showing general agreement among these three methods of detecting reduced myelination (Morbelli et al. 2018). Even though three beta amyloid-binding radiotracers have received US Food and Drug Administration (FDA) approval (Rabinovici et al. 2023), researchers and clinicians still disagree on how to optimize and standardize imaging protocols for measuring myelination. Consequently, procedures for identifying regions of interest and uptake cutoffs also vary widely between studies, making comparison of results difficult (Morbelli et al. 2018).

FDG-PET is useful for measuring activity not only in the brain but in the spine, organs, and peripheral nervous system (Surti et al. 2020). Earlier approaches to scanning the entire patient involved moving the scanner bed, but recent advances in sensor technology have made possible a field of view large enough to cover a typical adult body in-place (Surti et al. 2020). This leads to less motion noise and improved sensitivity, which in turn allows use of smaller tracer doses and measurement of tracer uptake and clearance dynamics (Surti et al. 2020).

PET for detecting inflammation

Because inflammation, possibly due to an autoimmune response to the body's own myelin, is a key feature of MS pathology (Haase and Linker 2021), mapping inflammation in the brain and body could yield vital insights. One method that researchers have attempted is to use FDG-PET to measure increased metabolic activity in regions of high inflammation (Paula Faria et al. 2014). In animal studies, this approach has worked well in the spinal cord but not in the brain. This may be due to the higher basal level of activity in the non-inflamed

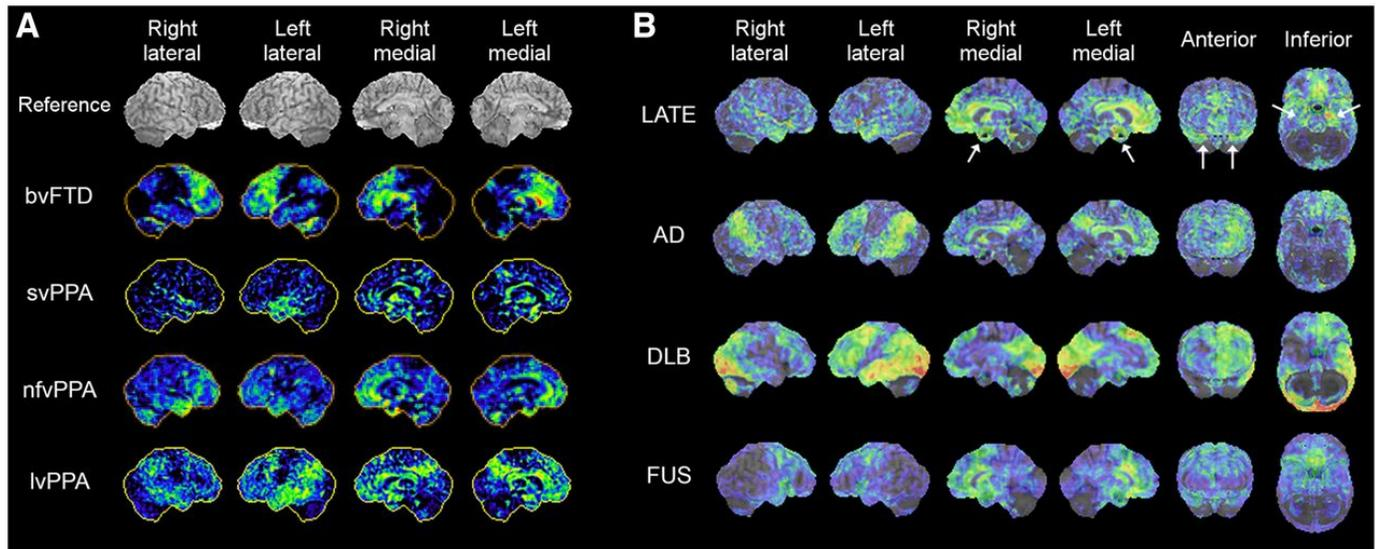

Figure 5: Example z-scores of FDG-PET images from patients with different neurodegenerative diseases relative to healthy controls. A. top to bottom: frontotemporal dementia behavioral variant (bvFTD), semantic variant primary progressive aphasia (svPPA), nonfluent variant primary progressive aphasia (nvfPPA), logopenic variant primary progressive aphasia (lvPPA); B. Images on this side are superimposed on the reference MRI image. top to bottom: limbic-predominant age-related TDP-43 encephalopathy (LATE), Alzheimer's disease (AD), dementia with Lewy bodies (DLB), fused in sarcoma (FUS). Reprinted from [Minoshima et al. 2022](#) per non-commercial reuse [license](#).

brain. Additionally, even when imaging does show clear changes in metabolic activity, interpretation is not straightforward: A study with 12 human MS patients found that lesions could be either hyper-metabolic when acute or hypo-metabolic when chronic ([Paula Faria et al. 2014](#)).

An alternate approach is to find radiotracers that bind to proteins indicative of inflamed tissue. While activated microglia, macrophages, and astrocytes increase expression of 18-kilo-Dalton translocator protein (TSPO) receptors ([Weijden et al. 2020](#)). [^{11}C]PK11195 is the first widely studied TSPO-binding tracer, but other, more specific experimental tracers can distinguish activation of microglia from activation of astrocytes, which provides additional diagnostic value, as microglial activation can promote tissue survival ([Weijden et al. 2020](#)).

From a meta-analysis of 156 case-control human studies, including 20 on MS, TSPO-PET holds some promise for differential diagnosis: "Widespread cGM [cortical gray matter] increases [in TSPO signal] were only present in AD and other neurodegenerative disorders" ([De Picker et al. 2023](#)). "Cortico-limbic increases were most prominent for AD [Alzheimer's disease], MCI [mild cognitive impairment], other neurodegenerative disorders, mood disorders, and multiple sclerosis... Thalamic involvement was observed for AD, other neurodegenerative disorders, chronic pain and functional disorders, and multiple sclerosis." ([De Picker et al. 2023](#)). TSPO-PET can identify localized inflammation and thereby help distinguish patients with neurological diseases from healthy individuals, but the overlap in biomarkers among different neurodegenerative diseases may complicate distinguishing among them.

Despite this challenge, after the initial diagnosis, TSPO-PET has shown clearer utility for tracking the course of the disease. Widespread uptake correlates with age, disease duration, disease progression, and disability ([Weijden et al. 2020](#)), and SPMS patients show higher uptake than do RRMS patients. Higher TSPO tracer uptake correlates with higher MRI contrast, another sign of inflammation, indicating that the two imaging modalities can confirm each other ([Weijden et al. 2020](#)), but TSPO-PET can also distinguish chronically inflamed lesions from

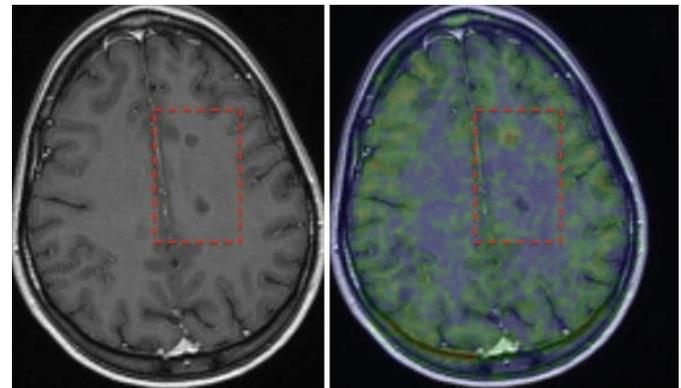

Figure 6: Left: A T1-weighted MRI image shows two similar-looking black holes outlined by a broken red line. Right: TSPO-PET shows high uptake in the chronically active lesion above and low uptake in the chronically inactive lesion below. Reprinted from [Airas et al. 2015](#) per [CC BY 4.0 license](#).

non-inflamed lesions even in cases where they look similar in MRI images (Figure 6) ([Airas et al. 2015](#)).

Conclusion

PET and MRI are two versatile imaging modalities, each with multiple imaging protocols that capture different features and provide different clues to a patient's condition. T1- and T2-weighted and diffusion tensor MRI tell us about the structure of the brain and body, including myelination of nerves. FDG-PET and functional MRI can measure local brain activity. PET using FDA-approved beta amyloid-binding radiotracers can detect differences in myelination, and researchers are testing ways of using PET to measure inflammation. Meanwhile, radiochemists collaborating with biochemists and immunochemists are currently working

to expand the library of radiotracers and to increase the variety and specificity of their binding properties. These different approaches all provide different kinds of evidence that help distinguish MS from other conditions and track the location and severity of damage to the nervous system. Imaging will continue to play an important role in the diagnosis and monitoring of MS in the future, and new approaches will enable a more nuanced understanding of the condition.

Citation

Brainiacs 2024 Volume 5 Issue 1 Edoc E96583810

Title: "What Can Medical Imaging Tell Us About Multiple Sclerosis?"

Authors: Adam Craig and Carl Taswell

Dates: created 2024-07-03, received 2024-07-14, presented 2024-06-22, updated 2024-09-04, published 2024-09-04, revised 2024-12-31
Copyright: © 2024 Brain Health Alliance

Contact: ctaswell@bhavi.us

NPDS: [LINKS/Brainiacs/Craig2024WCIMS](https://links.brainiacs.org/Craig2024WCIMS)

DOI: [10.48085/E96583810](https://doi.org/10.48085/E96583810)

Affiliations

Brain Health Alliance Virtual Institute, www.BHAVI.us, Ladera Ranch, California, USA.

References

- [1] L. Airas, E. Rissanen, and J. O. Rinne. "Imaging neuroinflammation in multiple sclerosis using TSPO-PET." *Clinical and Translational Imaging* 3.6 (Oct. 2015), pp. 461–473. ISSN: 2281-7565. DOI: [10.1007/s40336-015-0147-6](https://doi.org/10.1007/s40336-015-0147-6) (cited p. 4).
- [2] O. Andersen, A. Hildeman, M. Longfils, H. Tedeholm, et al. "Diffusion tensor imaging in multiple sclerosis at different final outcomes." *Acta Neurologica Scandinavica* 137.2 (2018), pp. 165–173 (cited p. 1).
- [3] J. R. Ballinger and J. Kozirowski. "Regulation of PET radiopharmaceuticals production in Europe." *Basic science of PET imaging* (2017), pp. 127–143 (cited p. 3).
- [4] K. M. Broadhouse. "The physics of MRI and how we use it to reveal the mysteries of the mind." *Frontiers for Young Minds* 7 (2019), pp. 1–7 (cited p. 2).
- [5] J. D. de Certaines and G. Cathelineau. "Safety aspects and quality assessment in MRI and MRS: a challenge for health care systems in Europe." *Journal of Magnetic Resonance Imaging: An Official Journal of the International Society for Magnetic Resonance in Medicine* 13.4 (2001), pp. 632–638 (cited p. 2).
- [6] L. J. De Picker, M. Morrens, I. Branchi, B. C. Haarman, et al. "TSPO PET brain inflammation imaging: A transdiagnostic systematic review and meta-analysis of 156 case-control studies." *Brain, Behavior, and Immunity* 113 (Oct. 2023), pp. 415–431. ISSN: 0889-1591. DOI: [10.1016/j.bbi.2023.07.023](https://doi.org/10.1016/j.bbi.2023.07.023) (cited p. 4).
- [7] J. G. Delfino. "US federal safety standards, guidelines and regulations for MRI systems: An overview." *Applied radiology* (2015) (cited p. 2).
- [8] C. E. Devine and O. Mawlawi. "Radiation safety with positron emission tomography and computed tomography." In: *Seminars in Ultrasound, CT and MRI*. Vol. 31. 1. Elsevier. 2010, pp. 39–45 (cited p. 3).
- [9] R. Galdes, O. Ciccirelli, F. Barkhof, N. De Stefano, et al. "The current role of MRI in differentiating multiple sclerosis from its imaging mimics." *Nature Reviews Neurology* 14.4 (2018), pp. 199–213 (cited p. 2).
- [10] S. Haase and R. A. Linker. "Inflammation in multiple sclerosis." *Therapeutic Advances in Neurological Disorders* 14 (Jan. 2021), p. 17562864211007687. ISSN: 1756-2864. DOI: [10.1177/17562864211007687](https://doi.org/10.1177/17562864211007687) (cited p. 3).
- [11] P. Herscovitch. "Regulatory agencies and PET/CT imaging in the clinic." *Current Cardiology Reports* 24.10 (2022), pp. 1361–1371 (cited p. 3).
- [12] S. Keevil, R. Padovani, S. Tabakov, T. Greener, and C. Lewis. *Introduction to medical physics*. CRC Press, 2022 (cited p. 2).
- [13] A. Mann, M. B. Farrell, J. Williams, and D. Basso. "Nuclear medicine technologists' perception and current assessment of quality: a Society of Nuclear Medicine and Molecular Imaging Technologist Section survey." *Journal of Nuclear Medicine Technology* 45.2 (2017), pp. 67–74 (cited p. 3).
- [14] D. J. Mikulis and T. P. Roberts. "Neuro MR: protocols." *Journal of Magnetic Resonance Imaging: An Official Journal of the International Society for Magnetic Resonance in Medicine* 26.4 (2007), pp. 838–847 (cited pp. 1, 2).
- [15] S. Minoshima, D. Cross, T. Thientunyakit, N. L. Foster, and A. Drzezga. "18F-FDG PET imaging in neurodegenerative dementing disorders: insights into subtype classification, emerging disease categories, and mixed dementia with copathologies." *Journal of Nuclear Medicine* 63.Supplement 1 (2022), 2S–12S (cited pp. 3, 4).
- [16] S. Morbelli, M. Bauckneht, S. Capitanio, M. Pardini, L. Roccatagliata, and F. Nobili. "A new frontier for amyloid PET imaging: multiple sclerosis." *European Journal of Nuclear Medicine and Molecular Imaging* 46.2 (Dec. 2018), pp. 276–279. ISSN: 1619-7089. DOI: [10.1007/s00259-018-4232-8](https://doi.org/10.1007/s00259-018-4232-8) (cited p. 3).
- [17] S. V. Musolino, J. DeFranco, and R. Schlueck. "The ALARA principle in the context of a radiological or nuclear emergency." *Health physics* 94.2 (2008), pp. 109–111 (cited p. 3).
- [18] K. Neal. *History of the Nuclear Medicine Technology Certification Board (NMTCB)*. 2020 (cited p. 3).
- [19] D. de Paula Faria, S. Copray, C. Buchpiguel, R. Dierckx, and E. de Vries. "PET imaging in multiple sclerosis." *Journal of Neuroimmune Pharmacology* 9.4 (May 2014), pp. 468–482. ISSN: 1557-1904. DOI: [10.1007/s11481-014-9544-2](https://doi.org/10.1007/s11481-014-9544-2) (cited pp. 3, 4).
- [20] G. D. Rabinovici, D. S. Knopman, J. Arbizu, T. L. Benzinger, et al. "Updated appropriate use criteria for amyloid and tau PET." *Alzheimer's & Dementia* 19 (2023), e078912 (cited p. 3).
- [21] M. A. Rocca, M. M. Schoonheim, P. Valsasina, J. J. Geurts, and M. Filippi. "Task- and resting-state fMRI studies in multiple sclerosis: From regions to systems and time-varying analysis. Current status and future perspective." *NeuroImage: Clinical* 35 (2022), p. 103076. ISSN: 2213-1582. DOI: [10.1016/j.nicl.2022.103076](https://doi.org/10.1016/j.nicl.2022.103076) (cited p. 2).
- [22] M. Siger. "Magnetic Resonance Imaging in Primary Progressive Multiple Sclerosis Patients: Review." *Clinical Neuroradiology* 32.3 (Mar. 2022), pp. 625–641. ISSN: 1869-1447. DOI: [10.1007/s00062-022-01144-3](https://doi.org/10.1007/s00062-022-01144-3) (cited pp. 2, 3).
- [23] S. Surti, A. R. Pantel, and J. S. Karp. "Total Body PET: Why, How, What for?" *IEEE Transactions on Radiation and Plasma Medical Sciences* 4.3 (May 2020), pp. 283–292. ISSN: 2469-7303. DOI: [10.1109/TRPMS.2020.2985403](https://doi.org/10.1109/TRPMS.2020.2985403) (cited p. 3).
- [24] M. K. Susselman. *PET Safety Manual*. UCLA Ahmanson-Lovelace Brain Mapping Center. 2015. URL: <http://www.bmap.ucla.edu/docs/PET%20Safety%20Manual.pdf> (cited p. 3).
- [25] C. W. van der Weijden, J. F. Meilof, and E. F. de Vries. "PET Imaging in Multiple Sclerosis." In: *PET and SPECT in Neurology*. Springer, Oct. 2020, pp. 893–916. ISBN: 9783030531683. DOI: [10.1007/978-3-030-53168-3_33](https://doi.org/10.1007/978-3-030-53168-3_33) (cited p. 4).